

SURGICAL PHOTO QUIZ

By

Presented by the Egyptian Group for Colorectal Surgeons

Ahmed A Abou-Zeid

Professor of Surgery Ain Shams University



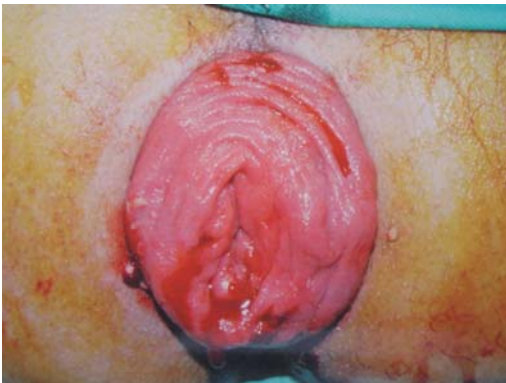

What is your diagnosis (Choose the best answer)

1. Definitely full thickness rectal prolapse
2. Most probably full thickness rectal prolapse
3. Definitely partial (mucosal) prolapse
4. Most probably partial (mucosal) prolapse
5. Further examination and investigations are required for definite diagnosis

The correct answer and a short comment on the condition will be presented in the next issue of the journal.