Laparoscopic-assisted lumboperitoneal shunt insertion with concomitant sleeve gastrectomy in obese patients with idiopathic intracranial hypertension: a retrospective comparative study with promising results

Mahmoud M. Mousa^a, Esam A. Mokbel^b, Ahmed Abdelmaksoud^a, Wael Omar^c, Amir F. Abdelhamid^d

Departments of ^aNeurosurgery, ^cGeneral Surgery and GIT Surgery, Faculty of Medicine, Helwan University, Helwan, Departments of ^bNeurosurgery, ^dGeneral Surgery and GIT Surgery, Faculty of Medicine, Tanta University, Tanta, Eqypt

Correspondence to Mahmoud M. Mousa, MD, PhD, Department of Neurosurgery, Faculty of Medicine, Helwan University, Helwan 11722, Egypt. Tel: +20 101 707 1223; e-mail: nourmousa2008@yahoo.com

Received: 30 January 2023 Revised: 2 March 2023 Accepted: 13 March 2023 Published: 9 June 2023

The Egyptian Journal of Surgery 2023, 42:204–211

Background

Lumboperitoneal shunts (LPS) have been described for the management of idiopathic intracranial hypertension (IIH). However, it is not a definitive treatment option for that disease. As IIH is strongly associated with obesity, laparoscopic sleeve gastrectomy (LSG) could be a promising option for IIH patients. Our study aimed to assess the safety and efficacy of the concomitant laparoscopic-assisted LPS and LSG, and to compare it to laparoscopic-assisted LPS alone in the management of obese patients with IIH.

Patients and methods

Thirty obese IIH patients were included in our retrospective analysis. Group A included 15 patients undergoing concomitant LPS and LSG, while group B included the remaining patients undergoing LPS alone. All patients were followed-up for 6 months with assessments of their manifestations and complications.

Results

Both study groups had comparable preoperative variables. There was a significant prolongation in the operative time in group A. The same group had excellent short-term weight loss. All preoperative manifestations, including headache, visual disturbances, and tinnitus, showed either resolution or significant improvement in both groups. The papilledema grades showed a significant decline in both groups. However, the improvement was more pronounced in group A after 3 and 6 months. The incidence of postoperative complications did not differ between the two groups.

Conclusion

Concomitant LPS and LSG are safe and effective combination for the management of IIH. The former provides early relief of symptoms, while the latter achieves effective and durable weight loss, which has a positive impact on IIH manifestations.

Keywords:

idiopathic intracranial hypertension, lumboperitoneal shunt, sleeve gastrectomy

Egyptian J Surgery 42:204–211 © 2023 The Egyptian Journal of Surgery 1110-1121

Introduction

Idiopathic intracranial hypertension (IIH) is a rare pathology that predominantly affects the obese female population [1]. It is characterized by an increase in intracranial pressure (ICP) with no abnormalities in either the composition or radiological imaging of the cerebrospinal fluid (CSF) [2,3]. Patients with IIH usually complain of headaches, visual disturbances, and pulsatile tinnitus [4]. Although that disease was previously described as 'benign intracranial hypertension' to distinguish it from malignant etiologies causing increased ICP, its course is not benign at all. The headaches are usually intractable and disabling for most patients. In addition, IIH could lead to permanent visual loss if left untreated because of the associated papilledema and optic nerve atrophy [5].

The management options for that disease include lifestyle changes (weight loss and exercise), medications (diuretics and corticosteroids), and surgery (fenestration of the optic nerve sheath or shunting procedures) [6,7]. Despite the availability of the previous multiple options, they are not definitive in nature, as they provide only symptomatic relief for IIH patients [8]. Moreover, the previously mentioned surgical interventions have their own complications and failure rates [9].

The relationship between obesity and IIH is documented [10-13]. Obesity is associated with

This is an open access journal, and articles are distributed under the terms of the Creative Commons Attribution-NonCommercial-ShareAlike 4.0 License, which allows others to remix, tweak, and build upon the work non-commercially, as long as appropriate credit is given and the new creations are licensed under the identical terms.

increased intra-abdominal and intrapleural pressures. This, in turn, leads to an increased cardiac filling pressure. Consequently, the venous pressure is increased resulting in a significant decline of the venous flow out of the brain and increased ICP [8,14]. Therefore, proper weight reduction could be a promising option for the treatment of this intractable pathology [8,15].

Multiple management options have been described for morbid obesity. However, bariatric surgery, including laparoscopic sleeve gastrectomy (LSG), remains the only effective and durable option for maintaining weight loss [16,17]. As the prevalence of obesity has increased in Egypt (about 40% of adult Egyptians are obese) [18], it is expected to encounter more IIH patients the Egyptian neurological in or neurosurgical settings. Multiple studies have reported that bariatric procedures could be a potential option for the management of IIH [19–21].

After intensive literature research, we did not find any previous studies describing the safety and efficacy of concomitant LSG and lumboperitoneal shunt (LPS) in the management of IIH patients. That was a good motive for us to conduct the current study, which aimed to assess the safety and efficacy of the previous combination and compare it to LPS alone in the management of obese patients with IIH.

Patients and methods

Our study represents a retrospective analysis of 30 patients diagnosed with IIH who were surgically managed, after failure of medical treatment at the Neurosurgery Departments of both Helwan and Tanta Universities in collaboration with the General Surgery Departments of the same universities from June 2020 till June 2022. Data collection started after gaining ethical approval from the local scientific and ethical committee of Helwan University. We collected the data of 15 consecutive obese IIH patients who were managed by LSG and LPS and included in group A. Group B included another 15 patients who were managed by only LPS and had matched age, sex, and BMI to group A. Patients whose BMI was less than 35 kg/m^2 or who had another surgical option for IIH rather than LPS were excluded from our analysis.

For both study groups, all patients received the standard preoperative evaluation, including history taking (with analysis of IIH-related symptoms), clinical neurological examination, and ophthalmological assessment (including visual acuity testing, perimetry, and a fundoscopic examination for papilledema). Papilledema was graded according to the 'Modified Frisel n Scale' [22]. Additionally, lumbar puncture was done for all participants, and the opening CSF pressure was recorded. Furthermore, all patients underwent brain MRI and MR venography to exclude the presence of organic lesions. The diagnosis of IIH was made based on the previous clinical and radiological data.

Patients in group A underwent additional investigations before LSG, including abdominal ultrasonography and esophagogastroduodenoscopy. Routine preoperative laboratory investigations were ordered for both groups prior to the operation.

Regarding the surgical procedure, patients in both groups had LPS in the lateral decubitus position, with their right side on top. We created a small longitudinal midline (Fig. 1) incision (about 2 cm in length) between the spinous processes of lumbar vertebrae 4 and 5. The proximal end of the LPS catheter was introduced into the thecal sac for about 8 cm. Another similar incision was created at the right flank, and the distal end of the LPS catheter was delivered via elastic feeding tube passed with long disc rongeur forceps (Fig. 2).

After that the patients in group A were turned to the French position, five laparoscopic ports were inserted; a supraumbilical one for the camera, two working ports at the right and left midclavicular line, the fourth trocar site for the assistant inserted at the left anterior axillary line and the last one at the same site of the flank incision. The surgeon stands on the patient left side with the monitor screen on the patient right side, then

Figure 1

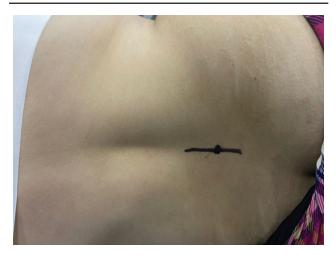

Performing the midline incision in the lateral decubitus position.

Figure 2

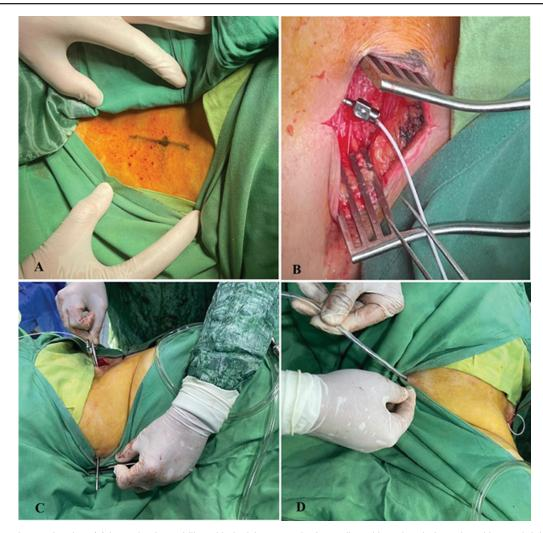

Intraoperative photos showing: (a) lower lumbar midline skin incision opposite L4–5 disc with patient in lateral position and right side up. (b) Insertion of spinal cannula inside the thecal sac then insertion of proximal end of LPS catheter after removal of trocar. (c) Starting of subcutaneous tunneling from midline back to flank incision with disc rongeur forceps. (d) Passage of elastic feeding tube through the tunnel with the distal end of LPS catheter inside. LPS, lumboperitoneal shunt.

a long grasper was inserted through the working port at the left side to exit through the right flank one, and then the distal end of the shunt catheter was grasped into the abdominal cavity, and fixed to the peritoneum by continuous sutures (Figs 3 and 4). After that, the surgeon changed his position to stand in between the patient legs, the first assistant on the right side of the operator and the camera man on his left side.

The LSG was done by devascularization of the greater gastric curve starting 4–6 cm from the pylorus, with division of the short gastric vessels until clear visualization of the angle of His and the left diaphragmatic crus. Then a 40-Fr bougie was inserted for calibration of the newly created gastric tube. Gastric transection was done via an endostapler, starting with green cartridges for the antrum, followed by yellow or blue ones for the remaining stomach. Clipping was done for any bleeding points over the staple line. Additionally, an intraoperative methylene blue test was performed to confirm the integrity of the staple line. The excised stomach was extracted through the largest working port (the left 1.5 cm working port), followed by abdominal desufflation and closure of abdominal wounds.

For group B, four working ports were inserted a supraumbilical one for the camera, two working ports at the right and left midclavicular line, the fourth trocar was inserted at the same site of the flank incision (Fig. 5). Then a long grasper was inserted through the working port at the left side to exit through the right flank one, and then the distal end of the shunt was grasped into the abdominal cavity, and fixed to the peritoneum by continuous sutures. The procedure ended by desufflating the abdominal cavity

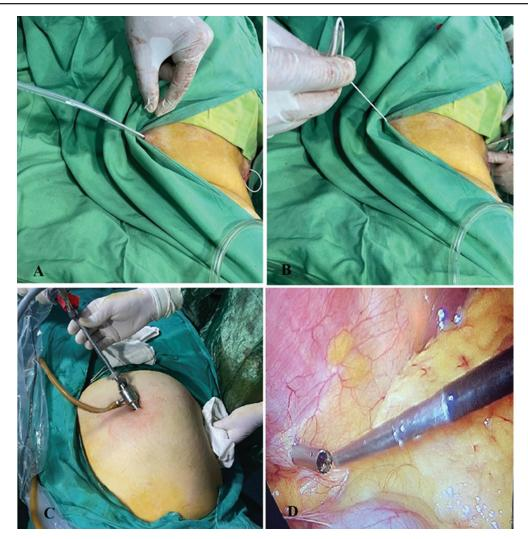

(a) Near complete passage of the feeding tube through the flank incision. (b) Complete passage of the LPS catheter through the flank incision. (c) Midline umbilical camera port and starting of the abdominal stage of procedure. (d) 5 mm trocar introduced through the mini flank incision through which long grasper is passed. LPS, lumboperitoneal shunt.

with closure of all wounds. The previous procedure was performed by the neurosurgeons with the assistance of the general surgeons mentioned in the authors' list of this manuscript.

Patients in both groups were discharged from the hospital on the first or second postoperative day. After removal of skin stitches (2 weeks after the operation), follow-up visits were scheduled for all cases at 1, 3, and 6 months after the operation. Improvement and/or resolution of IIH-related symptoms recorded. Also, were а fundus examination was done, and the papilledema grade was recorded using the same preoperative scale. Any postoperative complications were recorded in both groups, whether related to the shunting (migration, obstruction, or infection) or the LSG (leakage, hemorrhage, or gastric stenosis). For patients in group A, the degree of weight loss, expressed as the percentage of excess weight loss (%EWL) [23], was recorded.

Our data were collected, tabulated, then analyzed via the SPSS software for macOS (IBM SPSS statistics for windows, Version 23.0. Armonk, NY: IBM Corp). We presented our categorical data as numbers (with percentages) and compared between the two groups using the Fisher exact or χ^2 tests. Regarding numerical data, it was presented as mean (with SD) or median (with range). They were compared between the two groups using the Student *t* test or Mann–Whitney test, respectively, while they were compared within the same group at different time intervals using the paired *t* test or Wilcoxon signed-rank test, respectively. Any *P* value less than 0.05 was considered significant.

Figure 4

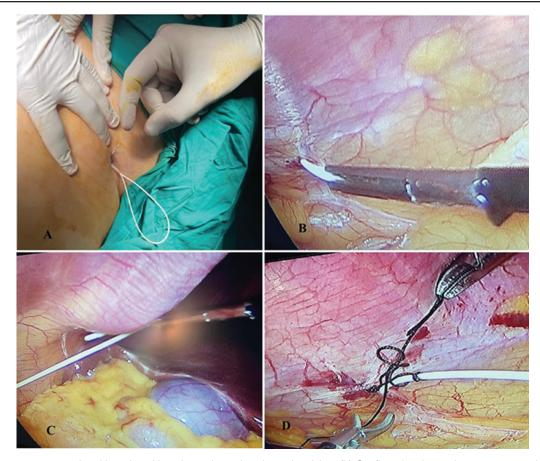

(a) The catheter was grasped and introduced into the peritoneal cavity under vision. (b) Confirmation that catheter was passed completely to peritoneal cavity. (c) The distal end of catheter was put in dependent hepatorenal recess. (d) Fixation of the catheter in the peritoneal cavity by multiple continuous ligatures.

Figure 5

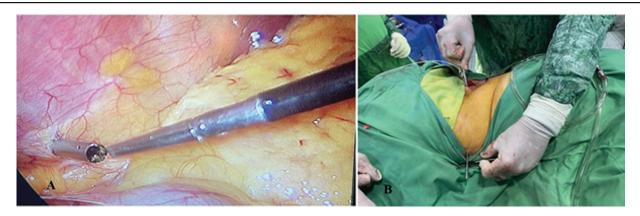

(a) Laparoscopic view showing the site of the right flank port used to grasp the distal end of the shunt. (b) Exteriorization of the grasper to grasp the distal end of the shunt.

Consent statement

This research was performed at the Department of General Surgery, Helwan University Hospitals. Ethical Committee approval and written, informed consent were obtained from all participants.

Results

Patients in group A had a mean age of 29.47 years, compared to 29.07 years in group B. Their BMI had mean values of 41.12 and 42.12 kg/m^2 in the previous two groups, respectively. Women represented the

Table 1	Basic demographic criteria	of patients in the t	wo study groups
---------	----------------------------	----------------------	-----------------

	Group A (<i>N</i> =15)	Group B (<i>N</i> =15)	P value
Age (years)	29.47±7.17	29.07±5.99	0.870
Sex [n (%)]			0.309
Male	1 (6.67)	0	
Female	14 (93.33)	15 (100)	
BMI (kg/m ²)	41.12±3.73	42.12±3	0.425
Presentation [n (%)]			
Headache	15 (100)	15 (100)	1
Visual changes	15 (100)	15 (100)	1
Tinnitus	4 (26.67)	3 (20)	0.666
Papilledema grade	3 (2–4)	3 (2–4)	1
Opening CSF pressure (cmH ₂ O)	31±4.28	33.47±3.94	0.112

CSF, cerebrospinal fluid.

majority of the study sample, as they constituted 93.33 and 100% of cases in our two groups, respectively. Only one man was included.

Regarding the clinical presentation of the included participants, all of them complained of headaches and visual changes. However, only 26.67 and 20% of patients in groups A and B, respectively, reported tinnitus. Preoperative fundoscopic examination revealed that papilledema grade ranged between two and four in both study groups (median=3). The opening CSF pressure of the included cases had mean values of 31 and 33.47 cmH₂O in the same two groups, respectively. As illustrated in Table 1, the previous parameters were statistically comparable between the two groups.

The combined procedure had significantly longer operative time compared to the single one (143.2 vs. 54.6 min, respectively; P < 0.001) (Table 2).

LSG was associated with excellent weight loss outcomes. The %EWL had mean values of 12.06, 28.83, and 49.09% 1, 3, and 6 months after the procedure, respectively (Table 3).

All patients in both groups reported either resolution or improvement of their preoperative symptoms after the operation (not shown in the tables).

The degree of papilledema showed a significant decline in both study groups when compared to its corresponding baseline value. Nonetheless, 3- and 6month assessments revealed the superiority of group A (Table 4).

As shown in Table 5, the incidence of shunt-related complications was statistically comparable between the

Table 2 Operative time in the two study groups

	Group A (<i>N</i> =15)	Group B (<i>N</i> =15)	P value
Operative time (min)	143.20±9.43	54.60±5.29	<0.001**

**Highly significant.

Table 3 The percentage of excess weight loss in group A at follow-up visits

	 F=720.265 P<0.001**
Ī	

%EWL, percentage of excess weight loss. **Highly significant.

Table 4 Changes of papilledema grades at follow-up visits

	Group A (N=15)	Group B (N=15)	P value
Preoperative	3 (2–4)	3 (2–4)	0.762
1 month	1 (0–3)	2 (0–4)	0.175
	<0.001**	0.002*	
3 months	0 (0–2)	1 (0–2)	0.048*
	<0.001**	<0.001**	
6 months	0 (0–1)	1 (0–2)	0.022*
	<0.001**	<0.001**	

*Significant. **Highly significant.

in the two study groups.

	Group A (<i>N</i> =15) [<i>n</i> (%)]	Group B (<i>N</i> =15) [<i>n</i> (%)]	P value
Obstruction	0	2 (13.33)	0.143
Migration	2 (13.33)	1 (6.67)	0.543
Infection	0	1 (6.67)	0.309

two study groups. However, all complications in group B required shunt revision, whereas the two migration cases encountered in group A only required the removal of the shunt as the patient reported no symptoms related to an increased ICP. No LSG-related complications were reported in our cases.

Discussion

This is the first study reporting the safety and efficacy of combined LPS and LSG in the management of obese patients diagnosed with IIH. This posed a great advantage in favor of our research. Although multiple studies have proven the effectiveness of bariatric procedures in improving the manifestations of IIH [19–21], that improvement is dependent on weight loss, and it becomes more evident with increased % EWL. That is why we combined the two procedures, to benefit from the rapid effect of LPS, especially that all of our participants had papilledema, as well as the delayed durable effect of LSG, in achieving weight loss.

Our patients had mean ages of 29.47 and 29.07 years in groups A and B, respectively. This is in agreement with previous studies which reported that IIH affects mainly individuals aging between 15 and 44 years [24,25].

One could notice that women represented the majority of our participants in both study groups. This is in agreement with a previous report that confirmed the relationship between female sex and IIH, and the authors attributed that association to the increased prevalence of obesity in women, in addition to endocrine and hormonal changes [26].

The reader should notice that there is almost no significant difference between the two groups regarding all preoperative parameters, which should decrease any bias skewing our findings in favor of one group rather than the other, despite the nonrandomized nature of our study.

Our study showed a significant increase in operative time in group A (P<0.001), and that is reasonable for performing two concomitant procedures in that group instead of only one procedure in group B. The increased operative time (about 1 h) was needed to perform the LSG. This is in accordance of Barakat *et al.* [27], who reported a mean operative time for LSG near ours (76.66±14.94 min).

In the current study, LSG was associated with excellent weight loss outcomes, as the %EWL had mean values of 12.06, 28.83, and 49.09% at the scheduled three follow-up visits, respectively. In a previous systematic review, the same parameter had median values of 34.7 and 45.2% after 3 and 6 months, respectively [28]. Additionally, Osman *et al.* [29] reported that 1-, 3-, and 6-month %EWL had mean values of 13.89, 34.48, and 53.37%, respectively. The previous studies coincide with ours regarding the efficacy of LSG in achieving adequate weight loss.

Our findings showed that both interventions were associated with either resolution or improvement of the reported preoperative symptoms, including headache, visual disturbances, and tinnitus. Likewise, a previous study also reported a gradual improvement of IIH-related manifestations (headaches and impaired vision) with complete resolution in most cases (87.5%) after LSG [30]. Moreover, Lainas et al. [31] reported that LSG led to a 93.3% resolution of headaches, with a significant improvement of the remaining presentations (visual symptoms and tinnitus). The previous two studies followed-up their patients for 2 years after the operation, which confirmed our concept that LSG is more effective with time, when adequate weight loss is achieved.One should notice the significant improvement of papilledema grades in group A compared to the other group at 3- and 6month visits. As weight loss began to be more apparent at these visits, the benefit of LSG begin to be more prominent, as it augmented the existing beneficial impact of LPS.

Our reported incidence of LPS-related complications lies within the reported range in the literature. The incidence of shunt obstruction ranges between 4 and 14%, while shunt infection ranges between 1 and 9% of cases [32–35]. Additionally, the incidence of shunt migration ranges between 14 and 30% in other studies [36–38].

Interestingly, all complications in group B required revision and insertion of a new shunt. However, the two migration cases encountered in group A did not present with recurrent IIH manifestations. Instead, they presented with a subcutaneous swelling about 5 months after surgery, and both of them were managed by shunt removal, with no need for the insertion of a new one, as both of them already achieved adequate weight loss, that was sufficient to control IIH manifestations. This should highlight the importance of LSG in achieving control of IIH manifestations when weight loss is adequate. However, that beneficial effect needs to be illustrated in more studies, including more cases with longer follow-up.

All in all, one could see that despite the effectiveness of both procedures in controlling most IIH-related symptoms, the combination of LPS and LSG did not add more significant morbidity. Instead, the combination eliminated the need for revision in two patients and yielded significant improvement in the papilledema compared to the isolated procedure.

Despite the unique nature of our study in handling a rare topic not previously addressed in the literature, it

has some drawbacks. Being retrospective in nature, small sample size, and lack of intermediate-term and long-term follow-up are the main ones. Therefore, it is recommended to conduct more studies in the future to cover the previously mentioned drawbacks.

Conclusion

Based on the preceding findings, concomitant LPS and LSG is a safe and effective combination for the management of IIH. The former provides early relief of symptoms, while the latter achieves effective and durable weight loss, which has a positive impact on the same manifestations.

Financial support and sponsorship N:1

Nil.

Conflicts of interest

There are no conflicts of interest.

References

- 1 Moreno ME, Del Carpio-O'Donovan R. Neuroimaging in the diagnosis and treatment of intracranial pressure disorders. Neurol Sci 2022; 44:845–858.
- 2 Jensen RH, Vukovic-Cvetkovic V, Korsbaek JJ, Wegener M, Hamann S, Beier D. Awareness, diagnosis and management of idiopathic intracranial hypertension. Life (Basel) 2021; 11:7.
- 3 Raoof N, Hoffmann J. Diagnosis and treatment of idiopathic intracranial hypertension. Cephalalgia 2021; 41: 472–478.
- 4 Wang MTM, Bhatti MT, Danesh-Meyer HV. Idiopathic intracranial hypertension: pathophysiology, diagnosis and management. J Clin Neurosci 2022; 95:172–179.
- 5 Ball AK, Clarke CE. Idiopathic intracranial hypertension. Lancet Neurol 2006; 5:433–442.
- 6 Toscano S, Lo Fermo S, Reggio E, Chisari CG, Patti F, Zappia M. An update on idiopathic intracranial hypertension in adults: a look at pathophysiology, diagnostic approach and management. J Neurol 2021; 268:3249–3268.
- 7 Wakerley BR, Mollan SP, Sinclair AJ. Idiopathic intracranial hypertension: Update on diagnosis and management. Clin Med (Lond) 2020; 20:384–388.
- 8 Sun WYL, Switzer NJ, Dang JT, Gill R, Shi X, de Gara C, et al. Idiopathic intracranial hypertension and bariatric surgery: a systematic review. Can J Surg 2020; 63:E123–e8.
- 9 Fridley J, Foroozan R, Sherman V, Brandt ML, Yoshor D. Bariatric surgery for the treatment of idiopathic intracranial hypertension. J Neurosurg 2011; 114:34–39.
- 10 Rowe FJ, Sarkies NJ. The relationship between obesity and idiopathic intracranial hypertension. Int J Obes Relat Metab Disord 1999; 23:54–59.
- 11 Friesner D, Rosenman R, Lobb BM, Tanne E. Idiopathic intracranial hypertension in the USA: the role of obesity in establishing prevalence and healthcare costs. Obes Rev 2011; 12:e372–e380.
- 12 Szewka AJ, Bruce BB, Newman NJ, Biousse V. Idiopathic intracranial hypertension: relation between obesity and visual outcomes. J Neuroophthalmol 2013; 33:4–8.
- 13 Ardissino M, Moussa O, Tang A, Muttoni E, Ziprin P, Purkayastha S. Idiopathic intracranial hypertension in the British population with obesity. Acta Neurochir (Wien) 2019; 161:239–246.
- 14 Sugerman HJ, DeMaria EJ, Felton WL3rd, Nakatsuka M, Sismanis A. Increased intra-abdominal pressure and cardiac filling pressures in obesity-associated pseudotumor cerebri. Neurology 1997; 49:507–511.
- 15 Subramaniam S, Fletcher WA. Obesity and weight loss in idiopathic intracranial hypertension: a narrative review. J Neuroophthalmol 2017; 37:197–205.

- 16 Cooiman MI, Kleinendorst L, Aarts EO, Janssen IMC, van Amstel HKP, Blakemore AI, *et al.* Genetic obesity and bariatric surgery outcome in 1014 patients with morbid obesity. Obes Surg 2020; 30:470–477.
- 17 Soong TC, Lee MH, Lee WJ, Almalki OM, Chen JC, Wu CC, et al. Longterm efficacy of bariatric surgery for the treatment of super-obesity: comparison of SG,RYGB, and OAGB. Obes Surg 2021; 31:3391–3399.
- 18 Aboulghate M, Elaghoury A, Elebrashy I, Elkafrawy N, Elshishiney G, Abul-Magd E, et al. The burden of obesity in Egypt. Front Public Health 2021; 9:718978.
- 19 Um S, Koleilat A, Dutson E, Mehran A. Laparoscopic vertical sleeve gastrectomy for the treatment of pseudotumor cerebri. Am Surg 2013; 79:E61–E62.
- 20 Soto FC, Antozzi P, Szomstein S, Cho MY, Zundel N, Locatelli E, et al. Indication for emergent gastric bypass in a patient with severe idiopathic intracranial hypertension: case report and review of the literature. Surg Obes Relat Dis 2005; 1:503–505.
- 21 Egan RJ, Meredith HE, Coulston JE, Bennetto L, Morgan JD, Norton SA. The effects of laparoscopic adjustable gastric banding on idiopathic intracranial hypertension. Obes Surg 2011; 21:161–166.
- 22 Scott CJ, Kardon RH, Lee AG, Frisén L, Wall M. Diagnosis and grading of papilledema in patients with raised intracranial pressure using optical coherence tomography vs clinical expert assessment using a clinical staging scale. Arch Ophthalmol 2010; 128:705–711.
- 23 Montero PN, Stefanidis D, Norton HJ, Gersin K, Kuwada T. Reported excess weight loss after bariatric surgery could vary significantly depending on calculation method: a plea for standardization. Surg Obes Relat Dis 2011; 7:531–534.
- 24 Radhakrishnan K, Ahlskog JE, Cross SA, Kurland LT, O'Fallon WM. Idiopathic intracranial hypertension (pseudotumor cerebri). Descriptive epidemiology in Rochester, Minn, 1976 to 1990. Arch Neurol 1993; 50:78–80.
- 25 Kesler A, Gadoth N. Epidemiology of idiopathic intracranial hypertension in Israel. J Neuroophthalmol 2001; 21:12–14.
- 26 Chen J, Wall M. Epidemiology and risk factors for idiopathic intracranial hypertension. Int Ophthalmol Clin 2014; 54:1–11.
- 27 Barakat HB, Swelam A, Elmahdy TM. Short-term outcomes of laparoscopic sleeve gastrectomy for super-obese egyptian patients – a single-center experience. Egypt J Surg 2020; 39:4.
- 28 Fischer L, Hildebrandt C, Bruckner T, Kenngott H, Linke GR, Gehrig T, et al. Excessive weight loss after sleeve gastrectomy: a systematic review. Obes Surg 2012; 22:721–731.
- 29 Osman S, Ali A, Marzouk M. A study on weight loss outcomes after laparoscopic sleeve gastrectomy. J Curr Med Res Pract 2019; 4:164– 169.
- 30 Abdelbaki TN, Gomaa M. Outcome of idiopathic intracranial hypertension after laparoscopic sleeve gastrectomy. Surg Obes Relat Dis 2020; 16:1195–1201.
- 31 Lainas P, El Soueidy T, Amor IB, Courie R, Perlemuter G, Gugenheim J, et al. Laparoscopic sleeve gastrectomy for the treatment of idiopathic intracranial hypertension in patients with severe obesity. Surg Obes Relat Dis 2020; 16:1971–1977.
- 32 Yadav YR, Pande S, Raina VK, Singh M. Lumboperitoneal shunts: review of 409 cases. Neurol India 2004; 52:188–190.
- 33 Aoki N. Lumboperitoneal shunt: clinical applications, complications, and comparison with ventriculoperitoneal shunt. Neurosurgery 1990; 26:998–1003. discussion 4.
- 34 Duthel R, Nuti C, Motuo-Fotso MJ, Beauchesne P, Brunon J. Complications of lumboperitoneal shunts. A retrospective study of a series of 195 patients (214 procedures). Neurochirurgie 1996; 42:83–89. discussion 9-90.
- 35 Yadav YR, Parihar V, Sinha M. Lumbar peritoneal shunt. Neurol India 2010; 58:179–184.
- 36 Kelman SE, Sergott RC, Cioffi GA, Savino PJ, Bosley TM, Elman MJ. Modified optic nerve decompression in patients with functioning lumboperitoneal shunts and progressive visual loss. Ophthalmology 1991; 98:1449–1453.
- 37 Ewaiss I, Roshdy A-S., Magdy S, Rashid M. Management of lumboperitoneal shunt complications in patients with idiopathic intracranial hypertension. Egypt J Hosp Med 2019; 74:1075–1078.
- 38 Elshirbiny MF, Badr H, ahmed A, serag S, Khalil AF. Migration complications of lumboperitoneal shunts. Egypt J Neurosurg 2022; 37: 36.